

EPIDURAL S
C5-1
21 Hz
12.0cm

2D
HPen
Gn 85
C 45
3 / 2 / 3



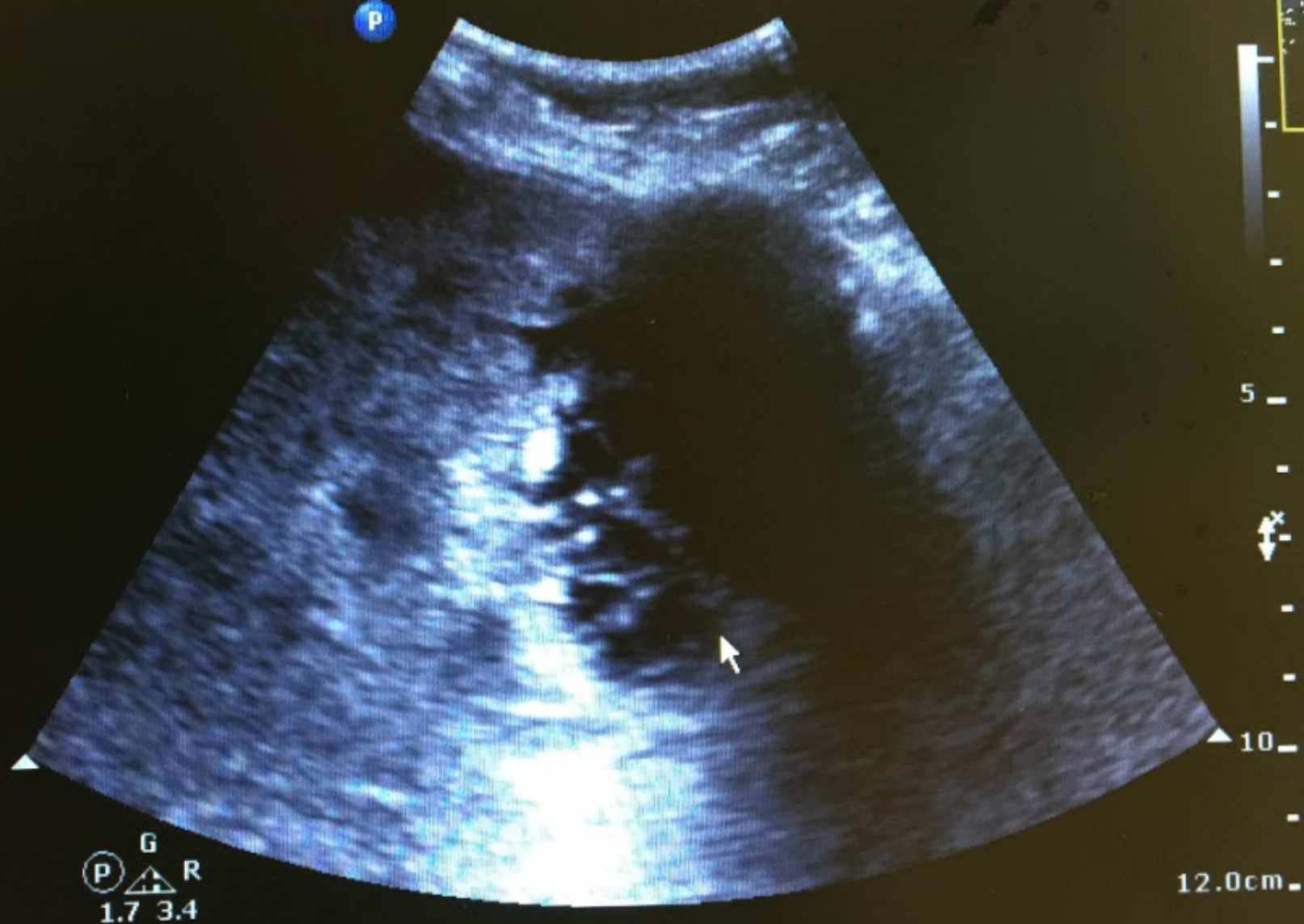

Fig. 1: Subcapsular liver hematoma on bedside abdominal ultrasound